Fig 1. Establishment of burn wound infection by subcutaneous and topical administration of *Pseudomonas aeruginosa*.



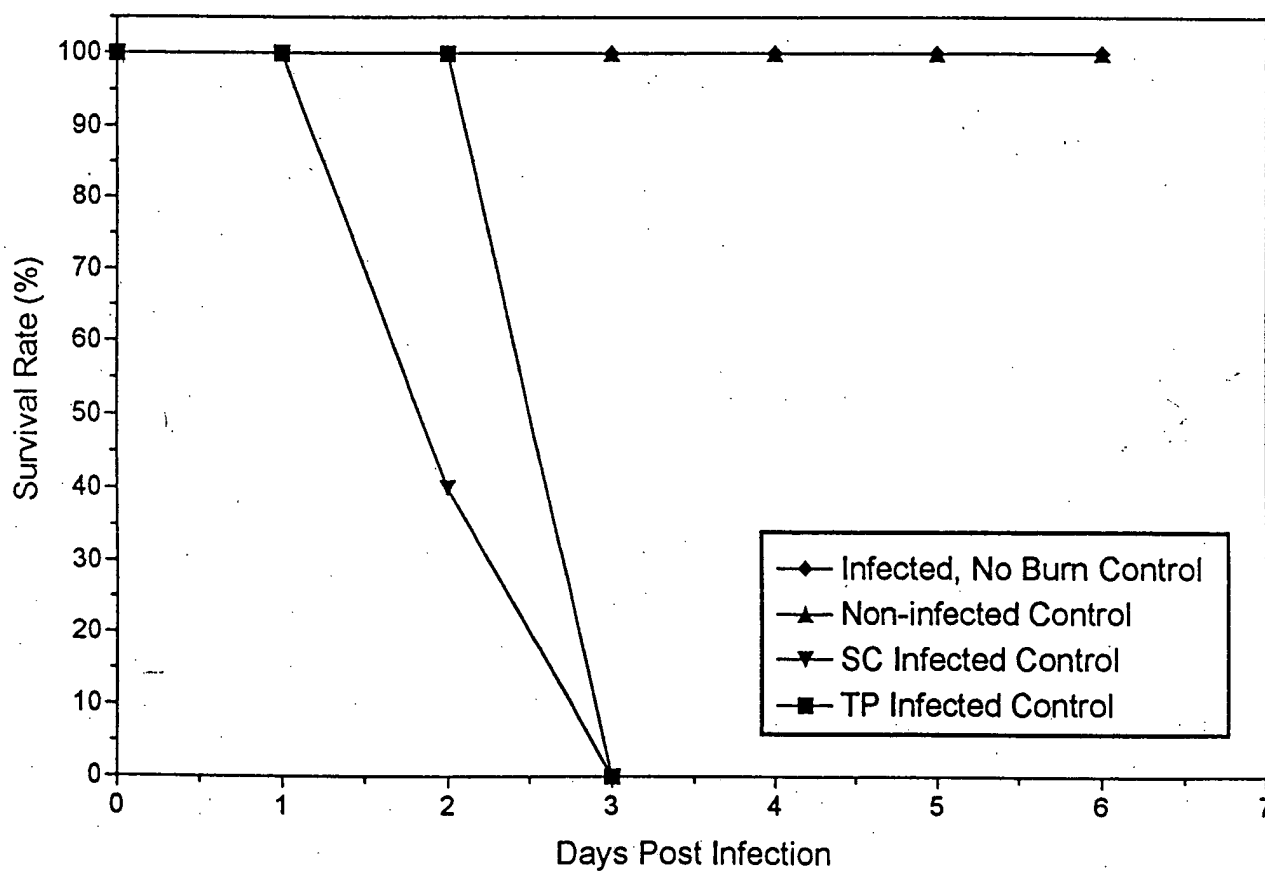

**Fig 2. Optimization of routes of nubirotic administration for the treatment of burn wound infection.**

